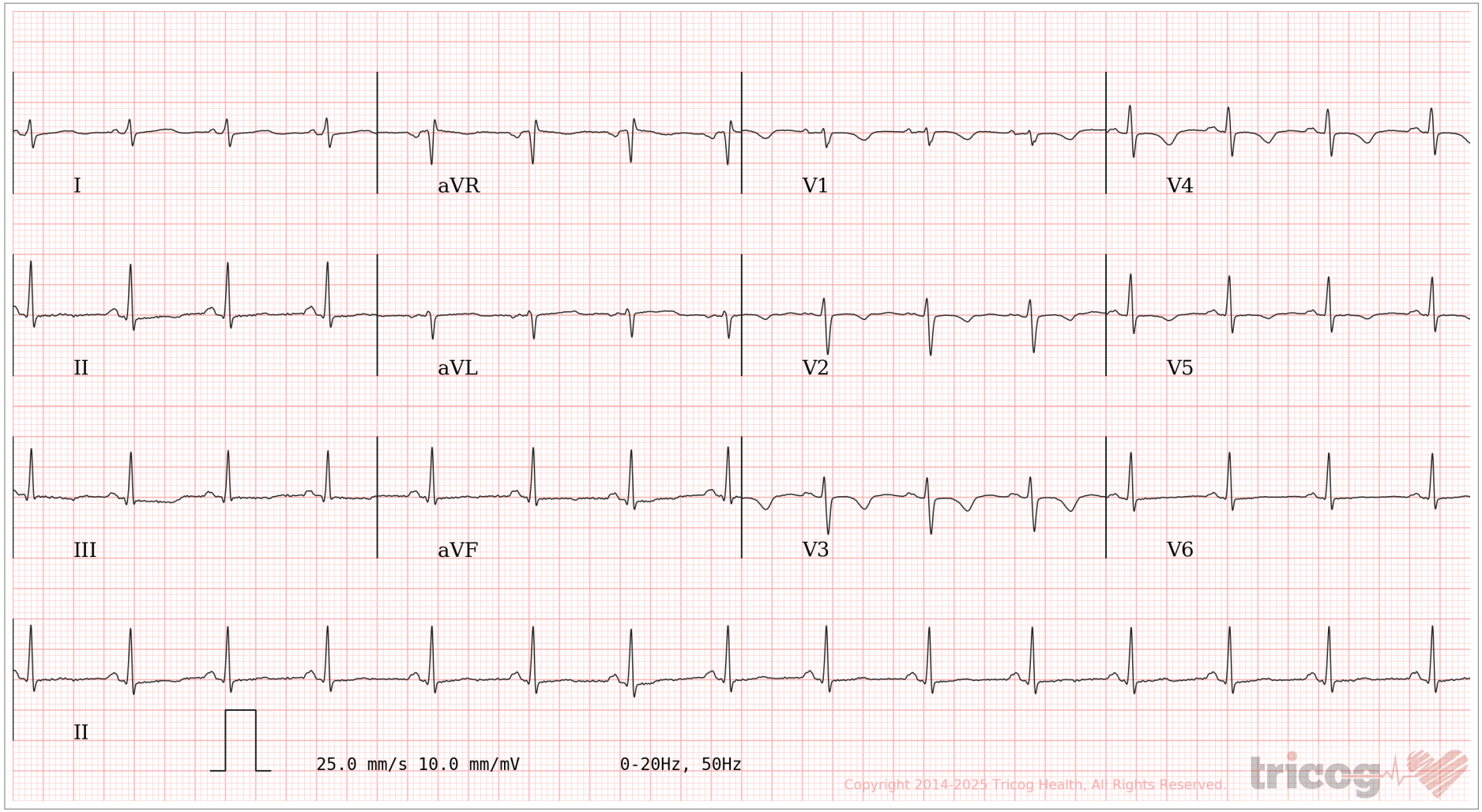
New Horizon College of Engineering Sanjeevani clinic

Age / Gender:	28/Female	Date and Time:	25th Jul 25 2:56 PM
Patient ID:	NH-1VX0	Referred by:	Amrutha Varshini D
Patient Name:	Anna Jogie		



Copyright 2014-2025 Tricog Health, AI Rights Reserved.

AR: 92bpm VR: 91bpm QRSD: 78ms QT: 342ms QTcB: 421ms PRI: 130ms P-R-T: 62° 88° NA

ECG Within Normal Limits: Sinus Rhythm. T wave inversions in anterior chest leads is a normal variant in females, however, please rule out ischemia. Please correlate clinically.

REPORTED BY

Dr Kavitha A

Disclaimer: Analysis in this report is based on ECG alone and should only be used as an adjunct to clinical history, symptoms and results of other invasive and non-invasive tests and must be interpreted by a qualified physician.